CHEEK TELANGIECTASIES

Before



After



CHEEK TELANGIECTASIES

Before



After



CHEEK TELANGIECTASIES

Before



After



CHIN HEMANGIOMA

Before



After



NOSE TELANGIECTASIES

Before



After



SPIDER NAEVUS

Before



After



NECK SPIDER ANGIOMA

Before



After



CHEEK TELANGIECTASIES

Before



After



SKIN REJUVENATION

Before



After



SPIDER

Before



After



VENOUS LAKE

Before



After



KERATOSIS

Before



After



LENTIGO SENILIS

Before



After



CHEEK LENTIGO

Before



After



PERIORAL SCAR

Before



After



UPPER LIP IDN

Before



After



SCAR FROM TRAUMATIC ABRASION

Before



After



BECKER NAEVUS

Before



After



IDN

Before



After



VERRUCOUS NAEVUS

Before



After



CALAZION

Before



After



PLANTAR WART

Before

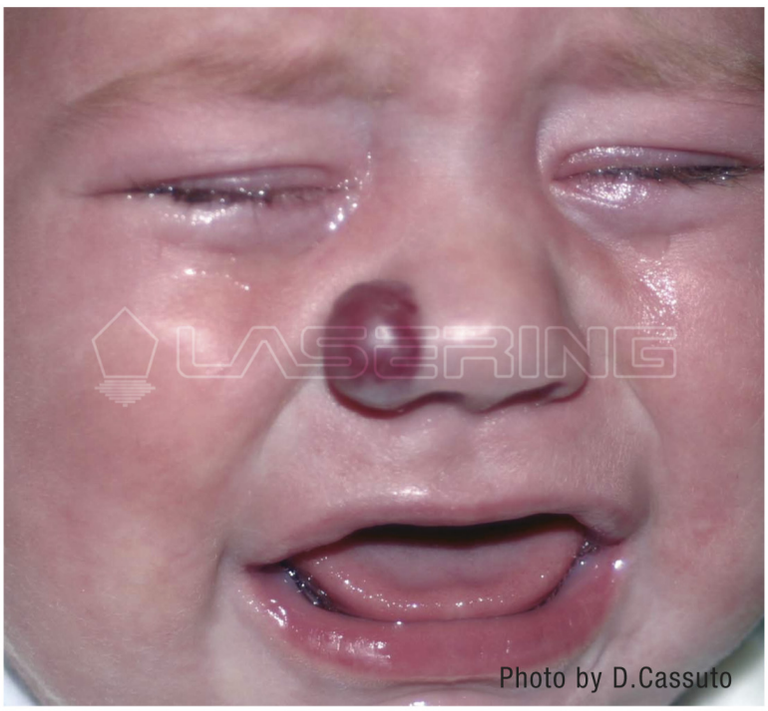


After



HEMANGIOMA

Before



After



FILLER REACTION

Before

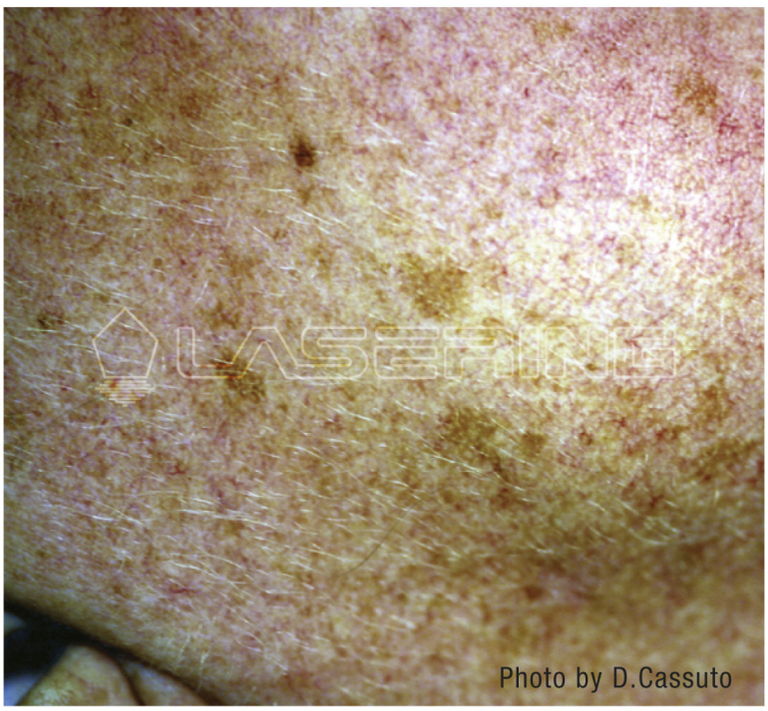


After

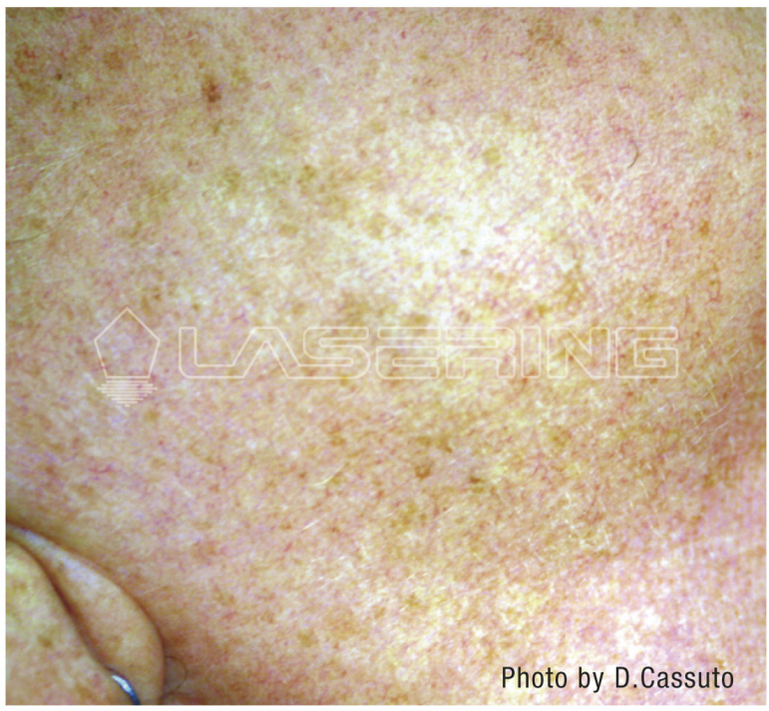


SKIN REJUVENATION

Before

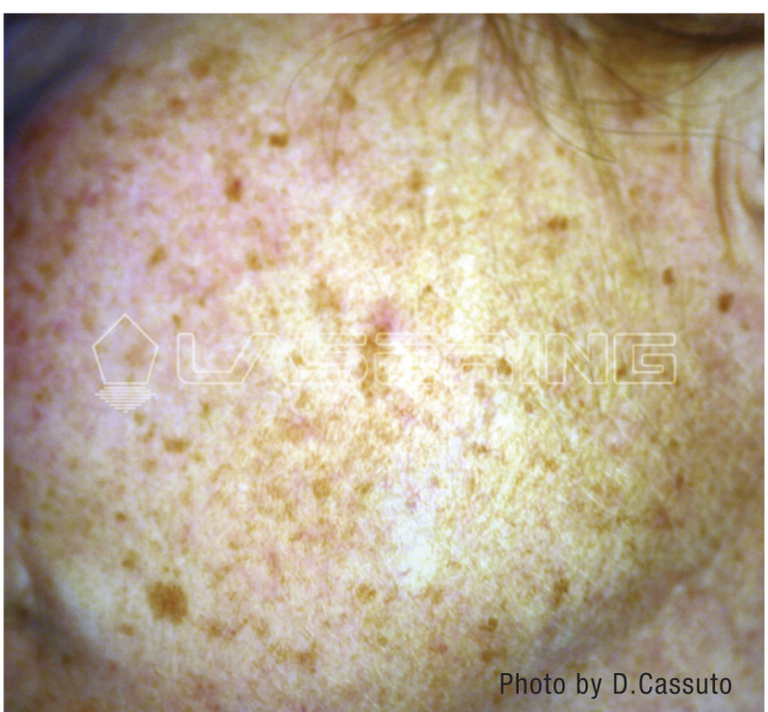


After



SKIN REJUVENATION

Before



After



SKIN REJUVENATION

Before



After



SKIN REJUVENATION

Before



After



SKIN REJUVENATION

Before



After



SKIN REJUVENATION

Before



After

